

# Outer Retinal Thickness Is Associated With Cognitive Function in Normal Aging to Intermediate Age-Related Macular Degeneration

Cynthia Owsley,<sup>1</sup> Gerald McGwin Jr.,<sup>1,2</sup> Thomas A. Swain,<sup>1,2</sup> Mark E. Clark,<sup>1</sup> Tracy N. Thomas,<sup>1</sup> Lukas Goerdt,<sup>1,3</sup> Kenneth R. Sloan,<sup>1</sup> Emily H. Trittschuh,<sup>4,5</sup> Yu Jiang,<sup>6,7</sup> Julia P. Owen,<sup>6,7</sup> Cecilia S. Lee,<sup>6,7</sup> and Christine A. Curcio<sup>1</sup>

<sup>1</sup>Department of Ophthalmology and Visual Sciences, Heersink School of Medicine, University of Alabama at Birmingham, Birmingham, Alabama, United States

<sup>2</sup>Department of Epidemiology, School of Public Health, University of Alabama at Birmingham, Birmingham, Alabama, United States

<sup>3</sup>Department of Ophthalmology, University of Bonn, Bonn, Germany

<sup>4</sup>VA Puget Sound Geriatric Research Education and Clinical Center, Seattle, Washington, United States

<sup>5</sup>Department of Psychiatry and Behavioral Sciences, School of Medicine, University of Washington, Seattle, Washington, United States

<sup>6</sup>Department of Ophthalmology, School of Medicine, University of Washington, Seattle, Washington, United States

<sup>7</sup>The Roger and Angie Karalis Johnson Retina Center, Seattle, Washington, United States

Correspondence: Cynthia Owsley, Department of Ophthalmology and Visual Sciences, Heersink School of Medicine, University of Alabama at Birmingham, 1720 University Blvd., Suite 609, Birmingham, AL 35233, USA; [cynthiaowsley@uabmc.edu](mailto:cynthiaowsley@uabmc.edu).

**Received:** February 19, 2024

**Accepted:** April 25, 2024

**Published:** May 8, 2024

Citation: Owsley C, McGwin G Jr., Swain TA, et al. Outer retinal thickness is associated with cognitive function in normal aging to intermediate age-related macular degeneration. *Invest Ophthalmol Vis Sci.* 2024;65(5):16. <https://doi.org/10.1167/iovs.65.5.16>

**PURPOSE.** Research on Alzheimer's disease (AD) and precursor states demonstrates a thinner retinal nerve fiber layer (NFL) compared to age-similar controls. Because AD and age-related macular degeneration (AMD) both impact older adults and share risk factors, we asked if retinal layer thicknesses, including NFL, are associated with cognition in AMD.

**METHODS.** Adults  $\geq 70$  years with normal retinal aging, early AMD, or intermediate AMD per Age-Related Eye Disease Study (AREDS) nine-step grading of color fundus photography were enrolled in a cross-sectional study. Optical coherence tomography (OCT) volumes underwent 11-line segmentation and adjustments by a trained operator. Evaluated thicknesses reflect the vertical organization of retinal neurons and two vascular watersheds: NFL, ganglion cell layer-inner plexiform layer complex (GCL-IPL), inner retina, outer retina (including retinal pigment epithelium–Bruch's membrane), and total retina. Thicknesses were area weighted to achieve mean thickness across the 6-mm-diameter Early Treatment of Diabetic Retinopathy Study (ETDRS) grid. Cognitive status was assessed by the National Institutes of Health Toolbox cognitive battery for fluid and crystallized cognition. Correlations estimated associations between cognition and thicknesses, adjusting for age.

**RESULTS.** Based on 63 subjects (21 per group), thinning of the outer retina was significantly correlated with lower cognition scores ( $P < 0.05$ ). No other retinal thickness variables were associated with cognition.

**CONCLUSIONS.** Only the outer retina (photoreceptors, supporting glia, retinal pigment epithelium, Bruch's membrane) is associated with cognition in aging to intermediate AMD; NFL was not associated with cognition, contrary to AD-associated condition reports. Early and intermediate AMD constitute a retinal disease whose earliest, primary impact is in the outer retina. Our findings hint at a unique impact on the brain from the outer retina in persons with AMD.

**Keywords:** age-related macular degeneration, aging, optical coherence tomography, cognition

Clinical retinal imaging in Alzheimer's disease (AD) has repeatedly demonstrated that the nerve fiber layer (NFL) is thinner in AD than in age-similar controls, starting with time-domain optical coherence tomography (OCT)<sup>1–8</sup> and continuing with spectral-domain OCT (SD-OCT).<sup>9,10</sup> Older adults with mild cognitive impairment (MCI),<sup>5</sup> an early stage of cognitive dysfunction in aging, and preclinical AD with-

out cognitive impairment<sup>11,12</sup> also have thinner NFLs. Other retinal layers may thin in AD,<sup>9</sup> and reduced overall macular thickness is associated with worse cognitive performance.<sup>2</sup> Very large community-based cross-sectional studies using scanning laser polarimetry,<sup>13</sup> confocal laser ophthalmoscopy,<sup>14</sup> and SD-OCT<sup>15</sup> have also found that a thinned NFL and reduced cognition are associated. Thus, a consis-



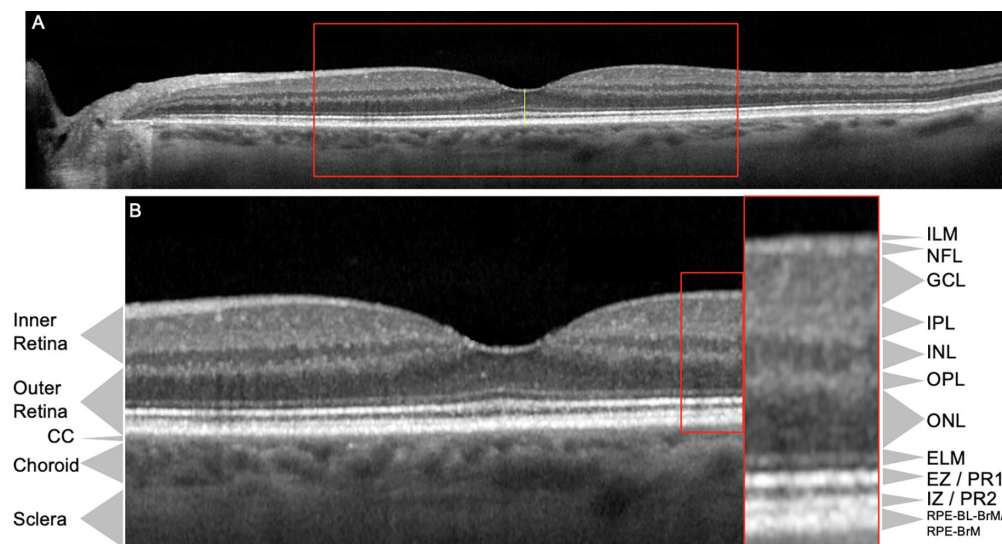

**FIGURE 1.** Retinal layer segmentation in a healthy aged macula. Left eye of a 77-year-old male participant, assessed at AREDS1 by color fundus photography. (A) In a foveal B-scan, the foveal center is defined as the rise of the ELM as demarcated with a *vertical yellow line*. (B) Enlarged view of the *red rectangle* in A. Individual layer segmentation reflects the vertical organization of retinal neurons and the two vascular watersheds: inner retina (NFL, GCL, IPL, and INL) and outer retina (OPL, ONL, ELM, EZ, IZ, RPE and its BL, BrM). We use the IN•OCT nomenclature.<sup>29</sup> In the Heidelberg Eye Explorer software, EZ is referred to as PR1, and IZ is referred to as PR2. CC, choriocapillaris; ILM, internal limiting membrane; NFL, nerve fiber layer; GCL, ganglion cell layer; IPL, inner plexiform layer; INL, inner nuclear layer; OPL, outer plexiform layer; ONL, outer nuclear layer; ELM, external limiting membrane; EZ, ellipsoid zone; IZ, interdigitation zone; RPE, retinal pigment epithelium; BL, basal lamina; BrM, Bruch's membrane; PR1, photoreceptor 1; PR2, photoreceptor 2.

tent finding across technologies and populations is thinning of the NFL, particularly in the peripapillary and/or macular region.<sup>16</sup>

Retinal imaging studies such as these have excluded participants with age-related macular degeneration (AMD), the major cause of irreversible vision loss in older adults in the United States.<sup>16–18</sup> Attempts to verify characteristic AD pathology such as amyloid within the retina have been controversial<sup>19</sup>; however, associations between AMD and AD have been reported in several epidemiologic studies.<sup>20–22</sup> AMD and AD both include neurodegeneration and share some risk factors such as advanced age, smoking, hypertension, vascular changes, oxidative stress, and inflammation.<sup>16,23,24</sup> The common risk factors are intriguing, given a conflicting association with the *APOE* genotype between the two conditions, a major paradox in human genetics. The *APOE*  $\epsilon 4$  allele is associated with an increased risk of AD and atherosclerotic cardiovascular disease and decreased risk of AMD, whereas the opposite is true for *APOE*  $\epsilon 2$ .<sup>25,26</sup> One proposed explanation is opposing effects of cholesterol efflux into systemic artery walls versus Bruch's membrane of the eye.<sup>27</sup> Neuropathologists have shown that cerebrovascular disease is common in AD and not in other neurodegenerations,<sup>28</sup> suggesting that this idea can be extrapolated to brain vessels.

Previous studies focused on the NFL, which contains ganglion cell axons passing to the brain, where many primary neurodegenerations begin. As OCT is non-invasive, repeatable, user friendly, and available in office settings, quantification of retinal layer thickness with OCT might be an easy and affordable tool to detect retinal abnormalities, including neurodegeneration in patients with brain disorders. A standardized nomenclature for SD-OCT is widely used (Fig. 1).<sup>29</sup> OCT is most useful for detection if cellular components of the hyper- and hyporeflexive bands

are incorporated into study designs. For example, the NFL also contains astrocytes, Müller glia, and microglia that may participate in overall thinning in addition to axon loss.

For our thickness studies, we have chosen to divide the retina into its two vascular watersheds. The inner retina is supplied by an intrinsic circulation functionally analogous to the cerebral vasculature, and the outer retina is supplied by the choroidal circulation, which features the highest blood flow per unit weight in the body. The choroid serves the prodigious energy needs of numerous photoreceptors, which share a metabolic ecosystem dependent on aerobic glycolysis by the retinal pigment epithelium (RPE) and Müller glia. Of note, some molecules, such as cholesterol, that are almost entirely synthesized endogenously by the brain are instead readily taken up on plasma lipoproteins by the RPE for transfer to retina.<sup>30,31</sup> Thus, the two vascular watersheds of retina reflect different metabolic requirements of the nearby cells, offering both a comparison and contrast to the brain.

Herein, we describe a cross-sectional study on the association between the thickness of retinal layers using OCT and cognitive function in persons on the AMD trajectory from normal aging to early and intermediate AMD. Given the focus of prior literature on NFL thickness, we assess the NFL, as well as the outer retina, inner retina, ganglion cell layer–inner plexiform layer complex (GCL–IPL), and the overall neurosensory retina, combining OCT reflectivity bands as shown in Figure 1. To our knowledge, this is the first examination of the question of which retinal layers are associated with cognitive function in eyes of known AMD status.

## METHODS

The protocol was approved by the Institutional Review Board of the University of Alabama at Birmingham (UAB)

and followed the tenets of the Declaration of Helsinki. Participants provided written informed consent after the nature and purpose of the study were described.

Participants ages 70 years old or older were recruited from the Callahan Eye Hospital Clinics at UAB, the faculty practice of the Department of Ophthalmology and Visual Sciences. All participants lived independently in the community. Three groups of participants were recruited: those with normal retinal aging and those with early or intermediate AMD. The electronic medical record (EMR) of the clinic was used to search patients with early or intermediate AMD using *International Classification of Diseases*, Tenth Revision (ICD-10) codes for these conditions (H35.30\*, H35.31\*, H35.36\*). An investigator (C.O.) screened each EMR for eligibility. Exclusion criteria were (1) diagnoses of any eye condition or disease in either eye in the EMR that can impair vision, including diabetic retinopathy, glaucoma, ocular hypertension, and a history of retina diseases other than AMD; (2) diagnoses of neurological conditions such as AD, frontotemporal dementia, preclinical AD, MCI, or cerebrovascular accident; (3) psychiatric disorders that could impair the ability to follow instructions; (4) diabetes; or (5) any medical condition that causes significant frailty or is thought to be terminal. Persons in normal macular health were recruited with the same criteria but did not have ICD-10 codes for AMD. All participants had intraocular lenses in both eyes.

Classification into the three groups was based on fundus photography on each eye with a digital camera (FF 450 Plus; Carl Zeiss Meditec, Jena, Germany) under dilation with 1% tropicamide and 2.5% phenylephrine hydrochloride. Group classification per eye was determined using the Age-Related Eye Disease (AREDS) nine-step classification system<sup>32</sup> by a trained and experienced grader. As previously described,<sup>33</sup> intragrader agreement was  $K = 0.88$ , and intergrader agreement with a second grader was  $K = 0.75$ . Normal aging was defined as grade 1, early AMD as grades 2 to 4, and intermediate AMD as grades 5 to 8.

The study visit consisted of a demographic review, cognitive testing, and multimodal imaging including OCT. Because fundus photography and OCT imaging were captured under dilated conditions, they were conducted at the end of the visit so dilation would not impact vision during the visual acuity and cognitive testing. A self-administered demographic questionnaire collected information on birthdate, gender, race, and ethnicity. Best-corrected visual acuity for each eye was measured with the Electronic Visual Acuity tester (M&S Technologies, Niles, IL, USA)<sup>34</sup> and was scored as the logarithm of the minimum angle of resolution (logMAR). Acuity was measured under photopic conditions at the same luminance level under which the cognitive tests were performed. Photopic contrast sensitivity was assessed in each eye using the Mars Chart,<sup>35</sup> scored letter by letter, and expressed as log sensitivity. The eye with better acuity and better contrast sensitivity defined these measures, as visual task performance in the cognitive tasks is driven by the eye with better function.

Cognition was assessed binocularly using the cognitive domain of the National Institutes of Health (NIH) Toolbox for Assessment of Neurological and Behavioral Function.<sup>36,37</sup> These tests included picture vocabulary, flanker inhibitory control and attention, list sorting working memory, dimensional change card sort, pattern comparison processing speed, picture sequence memory, oral reading recognition, oral symbol digit, and auditory verbal learning. The NIH

Cognitive Toolbox was originally designed for the general population, including adults living independently in the community, such as in our sample. Cognitive tests were administered using an app on an iPad (Apple, Cupertino, CA, USA) following the good testing practices provided in the Toolbox Administrator's Manual.<sup>38</sup> The app computes separate composite scores for both fluid cognitive abilities and crystallized cognitive abilities. Both scores are provided with and without age correction. Fluid cognitive ability refers to a person's capacity to process new information, learn, and solve problems. Crystallized ability refers to a person's knowledge, vocabulary, and reasoning based on acquired information. The age-corrected score compares the person's score to those in the NIH nationally representative normative sample at the same age, where a score of 100 indicates performance at the national average for persons in that age group. For example, a score of 115 or 85 would indicate that the score is 1 standard deviation above or below the national average of age-similar participants. Scores that are not age corrected compare the participant's score to those in the entire NIH Toolbox nationally representative normal score, regardless of age or any other variable. Higher scores mean better cognitive performance.<sup>39</sup>

We acquired SD-OCT volumes (Spectralis HRA+OCT; Heidelberg Engineering, Heidelberg, Germany;  $\lambda = 870$  nm; scan depth, 1.9 mm; axial resolution, 3.5  $\mu$ m per pixel in tissue; lateral resolution, 14  $\mu$ m per pixel in tissue), with automatic real-time averaging  $> 12$  and quality (signal-to-noise ratio) of 27 to 46 dB. B-scans ( $n = 121$  scans, spacing = 60  $\mu$ m) were horizontally oriented and centered over the fovea in a  $30^\circ \times 25^\circ$  (8.6  $\times$  7.2-mm) area. OCT was accomplished on all study eyes. The software allowed viewing of the 11-line segmentation available in the Heidelberg HEYEX software as an overlay on individual B-scans for adjustment by a trained operator (author T.T.). The foveal center was defined as the rise of the external limiting membrane (ELM), where cone photoreceptors are at their longest.<sup>40,41</sup> The adjusted 11-line segmentation was exported in .xml format and processed using custom software (LayerThickness\_ETDRS, available at <https://sites.imagej.net/CreativeComputation>) written in FIJI (Fiji Is Just ImageJ 2.0.0-rc-69/1.52p; National Institutes of Health, Bethesda, MD, USA).<sup>42</sup> The output was thicknesses in millimeters in the nine subfields of the Early Treatment of Diabetic Retinopathy Study (ETDRS)<sup>43</sup> grading grid. The thicknesses combined the outputs of the HEYEX segmentation (in parentheses) to reflect the vertical organization of retinal neurons and vascular watersheds (Fig. 1), as follows: NFL, GCL-IPL, inner retina (NFL + GCL + IPL + INL), outer retina (OPLtoELM + ELMtoPR1 + PR1toRPE + RPEtoBrM), and retina (inner retina + outer retina). Figure 1 illustrates the implementation of band segmentation in the context of the consensus nomenclature. Thicknesses were combined in an area-weighted manner in the statistical analysis (see next paragraph) to achieve mean thickness across the ETDRS grid. The area ratio of the central subfield, inner ring, and outer ring was 1:8:27.

Continuous and categorical data were summarized using mean (SD) and number (percent). The eye with the worse AREDS grade was chosen to define the retinal thickness variables; if the grades were the same, then one eye was randomly chosen. Analysis of covariance was used to compare cognition, visual function, and retinal thickness measures by AREDS category adjusting for age. Associations



between cognition scores and retinal layer thicknesses were evaluated using Spearman correlations, adjusting for age. The level of significance was  $P \leq 0.05$  (two-sided). All analyses were completed using SAS 9.4 (SAS Institute, Cary, NC, USA).

## RESULTS

There were 63 participants enrolled in the study: 21 with normal aging, 21 with early AMD, and 21 with intermediate AMD (Table 1). Those with early or intermediate AMD were significantly older than those with normal aging. The distributions of gender and race were similar in the three groups; approximately 2/3 of the sample were women, and approximately 90% were white of non-Hispanic origin. Visual acuity and contrast sensitivity for the better eye are shown in Table 2. There were no significant differences for visual acuity or contrast sensitivity when compared among groups. Visual acuity was approximately 20/20 in all groups. Contrast sensitivity was also highly similar in all groups, averaging 1.57 log sensitivity. Of our 63 participants, 62 were never-smokers (98.4%).

Fluid cognition and crystallized cognition scores did not differ among the groups, regardless of whether or not these scores were age corrected (Fig. 2). The outer retina was thinner in eyes with intermediate AMD compared to normal aging and early AMD but did not reach statistical significance ( $P = 0.053$ ); no other retinal thickness variables differed among the three groups (Fig. 3). Figure 4 shows representative fundus photographs and OCT scans for normal aging, early AMD, and intermediate AMD.

Table 3 lists the age-adjusted Spearman correlations for each retinal thickness variable with each of the cognition scores. The only significant correlation between retinal thickness and the cognition scores was for the outer retina ( $P < 0.05$ ); these correlations were of similar magnitudes for all cognition scores. No other retinal thickness variables were associated with cognition scores.

## DISCUSSION

In examining the association between cognition and retinal thickness in participants ranging from normal aging to intermediate AMD, we report that, among the current measures, only outer retinal thickness was associated with cognition. This contrasts with frequently reported findings that NFL thickness is associated with AD and cognitive function,<sup>1–10</sup> which we did not observe. In a community-based sample based in the Rhineland area of Germany,<sup>44</sup> outer retinal thickness was associated with magnetic resonance imaging variables including hippocampus and grey matter volumes. However, that study did not assess the aging to intermediate AMD trajectory, as we did, nor did it assess the association between retinal thickness and cognitive status. Others have studied brain images of AMD patients but without detailed retinal analysis.<sup>45</sup>

Early and intermediate AMD are stages of a disease whose first-order and primary impact is in the outer retina and its supporting vasculature, with functional changes in inner retinal layers occurring as circuitry eventually degrades.<sup>46</sup> How could outer retinal thickness reductions impact cognitive function? Our findings may hint at a uniquely shared factor impacting brain and outer retina in persons with AMD whose outer retina is degenerating. For example, Kim and colleagues<sup>47</sup> identified a thinning of the outer nuclear layer (ONL) and ellipsoid zone (EZ) in patients affected by frontotemporal dementia compared to healthy controls ( $n = 44$  and  $37$ , respectively), whereas no differences in inner retinal layer thickness were apparent. Further, thinning correlated significantly with Mini-Mental State Examination results (Spearman  $r = 0.44$ ).<sup>47</sup> The same authors hypothesized a role for microtubule-associated defects in these findings, and they identified ONL thinning and EZ abnormalities in mice with a confirmed *Rp1* mutation.<sup>48</sup> As RP1 and tau are both microtubule-associated proteins in photoreceptor cilia, this may be a possible explanation.<sup>49</sup>

TABLE 1. Demographic Characteristics of Sample Stratified by AMD Presence and Severity for the Worse Eye

	Total Sample ( $n = 63$ )	Normal Aging ( $n = 21$ )	Early AMD ( $n = 21$ )	Intermediate AMD ( $n = 21$ )	$P^*$
Age, mean (SD)	75.9 (3.7)	74.2 (2.9)	77.2 (4.17)	76.7 (4.5)	0.025
Gender, $n$ (%)					1.0
Men	17 (27.0)	6 (28.6)	5 (23.8)	6 (28.6)	
Women	46 (73.0)	15 (71.4)	16 (76.2)	1 (71.4)	
Race, $n$ (%)					1.0
Black	7 (11.1)	3 (14.3)	2 (9.1)	2 (9.1)	
White	56 (88.9)	18 (85.7)	30 (90.9)	20 (90.9)	

\* Comparison among the three groups.

TABLE 2. Visual Acuity, Contrast Sensitivity, and Fluid and Crystallized Cognitive Scores Stratified by AMD Presence

	Mean (SD)				Age-Adjusted $P^*$
	Total Sample ( $n = 63$ )	Normal Aging ( $n = 21$ )	Early AMD ( $n = 21$ )	Intermediate AMD ( $n = 21$ )	
Visual acuity (logMAR)	0.01 (0.10)	0.01 (0.1)	−0.01 (0.11)	0.03 (0.08)	0.368
Contrast sensitivity (log sensitivity)	1.57 (0.11)	1.56 (0.11)	1.57 (0.12)	1.58 (0.11)	0.675
Fluid cognition	85.1 (9.4)	87.8 (10.9)	81.3 (5.4)	86.2 (10.1)	0.197
Fluid cognition age-corrected	96.8 (13.5)	99.9 (15.5)	91.2 (7.4)	99.3 (14.9)	0.086
Crystallized cognition	109.0 (8.3)	110.6 (8.5)	107.8 (8.0)	108.8 (8.6)	0.430
Crystallized cognition age-corrected	105.7 (13.3)	108.1 (13.9)	103.7 (12.6)	105.4 (13.7)	0.444

\* Comparison among the three groups.



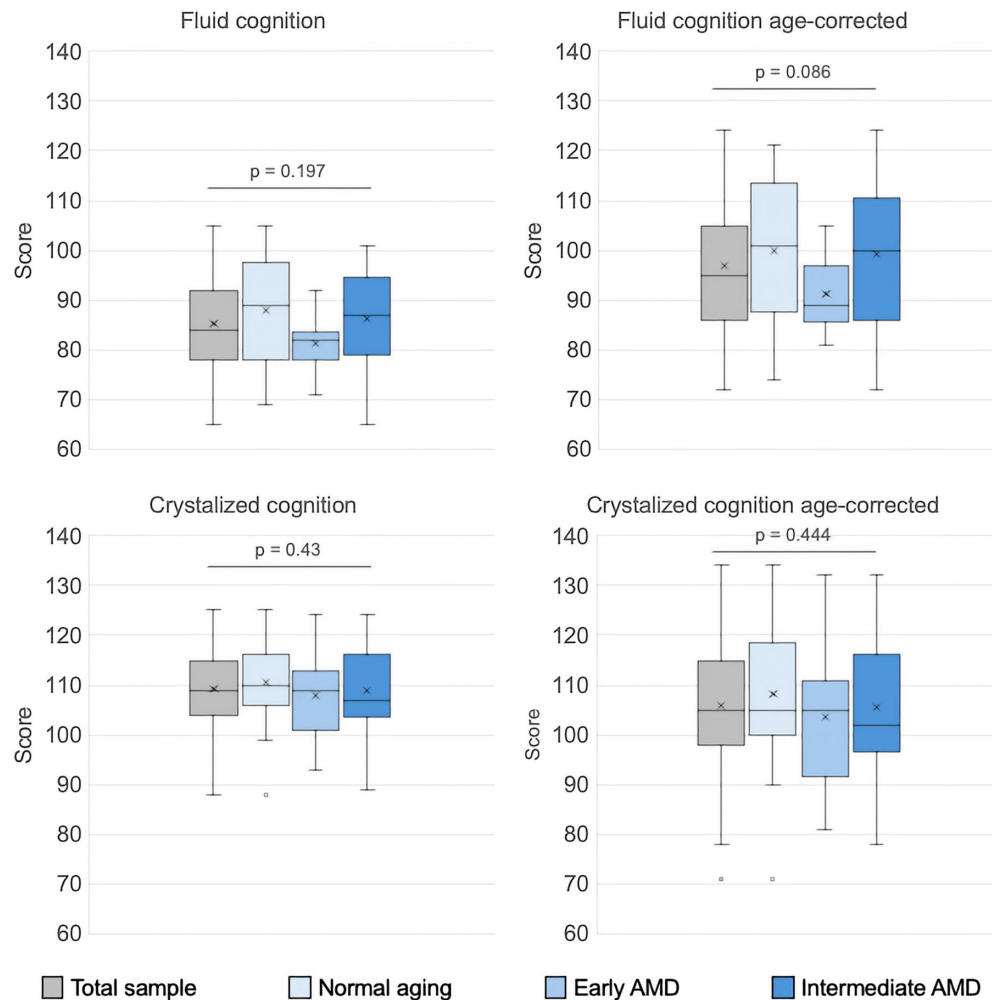

**FIGURE 2.** Boxplots for NIH Toolbox scores for fluid cognition, fluid cognition-adjusted, crystallized cognition, and crystallized cognition-adjusted, stratified by the three groups (normal aging, early AMD, intermediate AMD). Each group had 21 participants for a total of 63 participants. None of the cognition scores differed by group.

Although we did not find reduced thicknesses of the inner retina or its components, we note that retinal vascular changes in relation to cognition and AD are well documented. In a population-based study of 12,317 persons, rates of 20-year cognitive change adjusted for attrition were associated with moderate-to-severe retinopathy and aspects of arteriolar disintegrity (e.g., focal narrowing) observable in color fundus photographs.<sup>50</sup> In this same large population, retinopathy and generalized retinal arteriolar narrowing at midlife were associated with greater risk of all-cause dementia at 20 years.<sup>51</sup> Newer technology affords potentially greater vascular detail in necessarily smaller samples. Employing OCT angiography (OCTA), Belmont et al.<sup>52</sup> identified reduced retinal capillary vascular density and an enlarged foveal avascular zone in patients with AD compared to healthy controls ( $n = 26$  each). Enlargement was also seen in one study of preclinical biomarker-positive AD cases ( $n = 50$ )<sup>53</sup> and not in another ( $n = 13$ ).<sup>54</sup>

There is reason to suspect microvascular involvement in the outer retinal thinning seen in our study. Degraded microvascular activities such as provision of oxygen, nutrients, and essential angiocrine factors, as well as waste removal, can be expected to impact retinal function.

Dropout and dysfunction of the choriocapillaris endothelium is a prominent histologic feature of aging and early-to-intermediate AMD<sup>55</sup> that contributes to both drusen formation<sup>56</sup> and vision impairment.<sup>57</sup> Choriocapillaris flow signal by OCTA is diminished in patients with early-onset AD relative to controls.<sup>58</sup> In laboratory animals, healthy vessels can delay “inflammaging” and capillary rarefaction that otherwise result in inadequate multiorgan perfusion in advanced age.<sup>59</sup> Regarding macro vessels in the eye, choroidal vascularity (proportion of choroid that is vascular cross-sections) but not thickness differed significantly between aged normal and dry AMD eyes ( $n = 121$  and  $175$ , respectively).<sup>60</sup>

Our current data, due to sample size and cross-sectional study design, cannot establish or exclude any one mechanism underlying retinal involvement in brain disease. Research on the nerve fiber layer was launched by early reports of loss of optic nerve axons and retinal ganglion cells in eyes that lacked direct evidence of typical AD pathology.<sup>61–63</sup> Subsequent authors using OCT sought evidence of retrograde degeneration; for example, as the brain atrophies due to aging and neurodegeneration, ganglion cell axons in the NFL may die back in concert.<sup>9</sup> In our sample, any differences in NFL thickness between stages of AMD were small



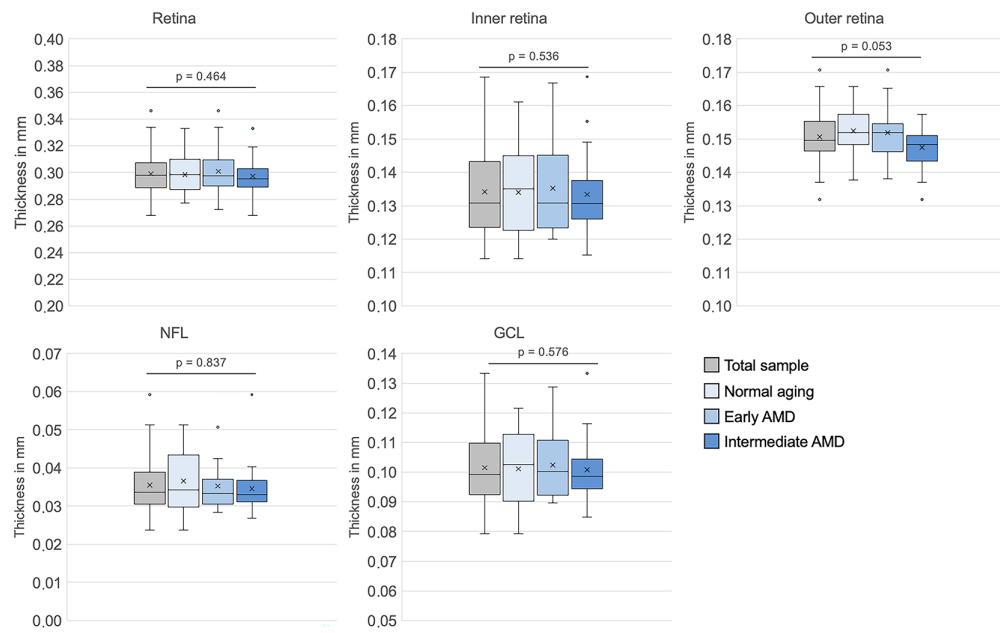

**FIGURE 3.** Boxplots for retinal thickness (in mm) for the overall retina, inner retina, outer retina, NFL, and GCL stratified by the three groups (normal aging, early AMD, intermediate AMD). Each group had 21 participants for a total of 63 participants. None of the retinal thickness variables differed by group.



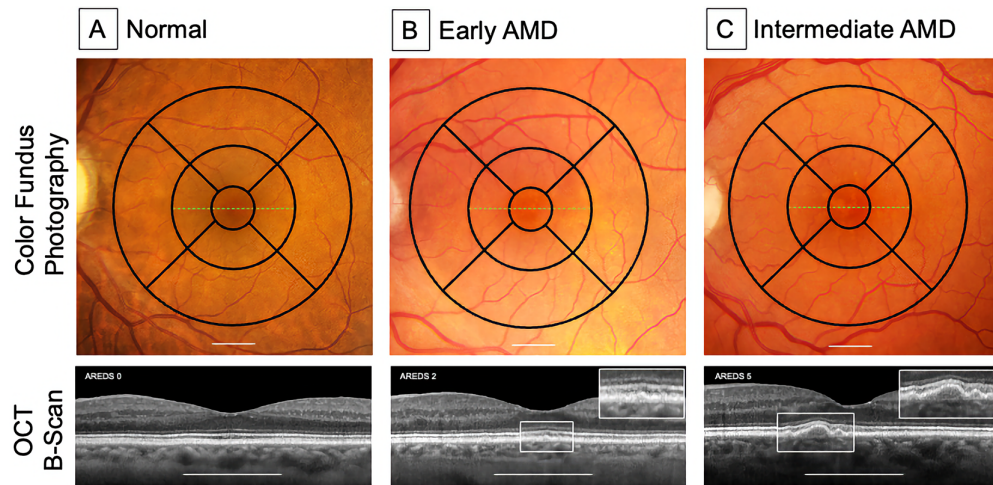

**FIGURE 4.** AMD disease stages by AREDS nine-step classification system for three left eyes representing normal aging, early AMD, and intermediate AMD. Green dotted line shows OCT B-scan position and extent. White insets highlight drusen on OCT B-scans (magnification, 250%). Scale bar: 1 mm (white line). (A) Male, 77 years old; (B) female, 82 years old; (C) female, 74 years old.

**TABLE 3.** Age-Adjusted Spearman Correlations Between Cognition Variables and Retinal Thickness Variables

Cognitive Variables	Retinal Thickness (mm) Variables									
	Outer Retina		Inner Retina		NFL		GCL		Retina	
	Correlation	P	Correlation	P	Correlation	P	Correlation	P	Correlation	P
Fluid cognitive composite	0.260	0.041*	0.156	0.226	0.199	0.120	0.202	0.115	0.233	0.068
Age-corrected fluid cognitive composite	0.263	0.039*	0.166	0.197	0.199	0.120	0.209	0.103	0.243	0.057
Crystallized cognitive composite	0.263	0.039*	−0.051	0.692	−0.071	0.584	−0.015	0.912	0.041	0.752
Age-corrected crystallized cognitive composite	0.272	0.032*	−0.039	0.766	−0.048	0.711	0.002	0.991	0.050	0.698

\* Statistically significant  $P < 0.05$ .

relative to those seen in outer retina. Although our project was conceived with vascular attenuation or pathology as possible mechanisms affecting both retina and brain,<sup>64</sup> direct tests of these ideas in this cohort are intended for the future. Other mechanisms that may impact both retina and brain are populations of microglia that reflect specific niches and phases of neurodegenerative disease, infiltration by circulating immune cells, long-term effects of prior infection, and the impact of microbiota on inflammation and nutrient absorption.<sup>65–67</sup> Some of these processes may be visible in the retina with new imaging technologies.

A strength of our study is that we documented that visual acuity and contrast sensitivity are at a sufficient level for valid cognitive testing and are similar across groups. Thus, detection of the test stimuli was not impacted by visual impairment in these participants. Another strength is the use of a standardized color fundus photography grading system for AMD pathology, which, despite the limitations, is repeatable and widely used until such a time when OCT-based grading systems became available. We expanded the examination of retinal layer thickness beyond the NFL to include layers affected by early and intermediate AMD. OCT layer segmentation was manually checked by a trained reviewer on images centered on the longest and finest foveal cones, rather than the point of fixation or the thinnest point in the central subfield; we view these cones as the most biologically defensible origin of a retinal coordinate system. A limitation is the relatively small sample of participants across groups, yet we were able to identify significant associations in four key cognitive variables from the NIH Toolbox assessment with the outer retina. A larger sample size with greater statistical power may have revealed associations with other retinal layers, yet we saw cognition–outer retinal layer associations in the current sample. Another limitation is that our participants may have had undiagnosed AD, preclinical AD, frontotemporal dementia, or MCI which was not listed in the EMR.

In a forthcoming analysis of this sample of older adults on the AMD trajectory but not having AD, we explore a relationship between outer retina thinning and both hippocampal volume loss and cortical thinning in brain regions typically associated with AD. We are also currently examining OCTA in the retinas of these participants to examine potential associations with brain angiographic features. Together these studies can serve as preliminary information to motivate hypotheses for a more comprehensive examination of the potential associations between AMD and AD, two of the most common and devastating neurodegenerations of aging.

### Acknowledgments

Supported by grants from the National Institutes of Health (R01EY029595-S1, P30EY03039, and R01AG060942) and Deutsche Forschungsgemeinschaft (GO 4009/1-1), and by Research to Prevent Blindness, Eyesight Foundation of Alabama, Dorsett Davis Discovery Fund, and Alzheimer's Drug Discovery Foundation.

Disclosure: C. Owsley, Johnson & Johnson Vision (C); G. McGwin, Jr., None; T.A. Swain, None; M.E. Clark, None; T.N. Thomas, None; L. Goerdt, BioEQ/Formycon (C); K.R. Sloan, None; E.H. Trittschuh, None; Y. Jiang, None; J.P. Owen, None; C.S. Lee, None; C.A. Curcio, Apellis (C), Annexon (C), Astellas (C), Boehringer Ingelheim (C), Character

Biosciences (C), Genentech/Hoffman LaRoche (R), Heidelberg Engineering (R), Mobius (C), Osanni (C)

### References

1. Parisi V, Restuccia R, Fattapposta F, Mina C, Bucci MG, Pierelli F. Morphological and functional retinal impairment in Alzheimer's disease patients. *Clin Neurophysiol*. 2001;112:1860–1867.
2. Iseri PK, Altinas Ö, Tokay T, Yüksel N. Relationship between cognitive impairment and retinal morphological and visual functional abnormalities. *J Neuroophthalmol*. 2006;26:18–24.
3. Paquet C, Boissonnot M, Roger F, Dighiero P, Gil R, Hugon J. Abnormal retinal thickness in patients with mild cognitive impairment and Alzheimer's disease. *Neurosci Lett*. 2007;420:97–99.
4. Berisha F, Feke GT, Trempe CL, McMeel JW, Schepens CL. Retinal abnormalities in early Alzheimer's disease. *Invest Ophthalmol Vis Sci*. 2007;48:2285–2289.
5. Kesler A, Vakhapova V, Korczyn AD, Naftaliev E, Neudorfer M. Retinal thickness in patients with mild cognitive impairment and Alzheimer's disease. *Clin Neurol Neurosurg*. 2011;113:523–526.
6. Marziani E, Pomati S, Ramolfo P, et al. Evaluation of retinal nerve fiber layer and ganglion cell layer thickness in Alzheimer's disease using spectral domain optical coherence tomography. *Invest Ophthalmol Vis Sci*. 2013;54:5953–5958.
7. Ascalo FJ, Cruz N, Modrego PJ, et al. Retinal alternations in mild cognitive impairment and Alzheimer's disease: an optical coherence tomography study. *J Neurol*. 2014;261:1522–1530.
8. Liu D, Zhang L, Li Z, et al. Thinner changes of the retinal nerve fiber layer in patients with mild cognitive impairment and Alzheimer's disease. *BMC Neurol*. 2015;15:14.
9. Garcia-Martin E, Bambo MP, Marques ML, et al. Ganglion cell layer measurements correlated with disease severity in patients with Alzheimer's disease. *Acta Ophthalmol*. 2016;94:e454–e459.
10. Cunha JP, Proenca R, Dias-Santos A, et al. OCT in Alzheimer's disease: thinning of the RNFL and superior hemiretina. *Graefes Arch Clin Exp Ophthalmol*. 2017;255:1827–1835.
11. Byun MS, Park SW, Lee JH, et al. Association of retinal changes with Alzheimer disease neuroimaging biomarkers in cognitively normal individuals. *JAMA Ophthalmol*. 2021;139:548–556.
12. Santos CY, Johnson LN, Sinoff SE, Festa EK, Heindel WC, Snyder PJ. Change in retinal structural anatomy during the preclinical stage of Alzheimer's disease. *Alzheimers Dement*. 2018;10:196–209.
13. van Koolwijk LME, Despriet DDG, Van Duijn CM, et al. Association of cognitive functioning with retinal nerve fiber thickness. *Invest Ophthalmol Vis Sci*. 2009;50:4576–4580.
14. Khawaja AP, Chan MPY, Yip JLY, et al. Retinal nerve fiber layer measures and cognitive function in the EPIC-Norfolk Cohort Study. *Invest Ophthalmol Vis Sci*. 2016;57:1921–1926.
15. Ko F, Muthy ZA, Gallacher J, et al. Association of retinal nerve fiber layer thinning with current and future cognitive decline. A study using optical coherence tomography. *JAMA Neurol*. 2018;75:1198–1205.
16. Lee CS, Apte RS. Retinal biomarkers of Alzheimer disease. *Am J Ophthalmol*. 2020;218:337–341.
17. Alber J, Goldfarb D, Thompson LI, et al. Developing retinal biomarkers for the earliest stages of Alzheimer's disease:



- what we know, what we don't, and how to move forward. *Alzheimers Dement.* 2020;16:229–243.
18. Snyder PJ, Alber J, Alt C, et al. Retinal imaging in Alzheimer's and neurodegenerative diseases. *Alzheimers Dement.* 2021;17:103–111.
  19. Alber J, Bouwman F, Rissman RA, et al. Retinal pathology as a target for biomarkers for Alzheimer's disease: current status, ophthalmopathological background, challenges, and future directions. *Alzheimers Dement.* 2024;20:728–740.
  20. Lee CS, Larson EB, Gibbons LE, et al. Associations between recent and established ophthalmic conditions and risk of Alzheimer's disease. *Alzheimers Dement.* 2019;15:34–41.
  21. Choi S, Jahng WJ, Park SM, Jee D. Association of age-related macular degeneration on Alzheimer or Parkinson disease: a retrospective cohort study. *Am J Ophthalmol.* 2020;210:41–47.
  22. Shang X, Zhu Z, Wang W, Ha J, He M. The association between vision impairment and incidence of dementia and cognitive impairment. *Ophthalmology.* 2021;128:1135–1149.
  23. Kaarniranta K, Salminen A, Haapasalo A, Soininen H, Hiltunen M. Age-related macular degeneration (AMD): Alzheimer's disease in the eye? *J Alzheimers Dis.* 2011;24:615–631.
  24. Blazes M, Lee CS. Understanding the brain through aging eyes. *Adv Geriatr Med Res.* 2021;3:e210008.
  25. Klaver CCW, Kliffen M, van Duijn CM, et al. Genetic association of apolipoprotein E with age-related macular degeneration. *Am J Hum Genet.* 1998;63:200–206.
  26. Hu ML, Quinn J, Xue K. Interactions between apolipoprotein E metabolism and retinal inflammation in age-related macular degeneration. *Life (Basel).* 2021;22:635.
  27. Curcio CA, Johnson M, Huang JD, Rudolf M. Aging, age-related macular degeneration, and the response-to-retention of apolipoprotein B-containing lipoproteins. *Prog Ret Eye Res.* 2009;28:393–422.
  28. Toledo JB, Arnold SE, Raible K, et al. Contribution of cerebrovascular disease in autopsy confirmed neurodegenerative disease cases in the National Alzheimer's Coordinating Center. *Brain.* 2013;136:2697–2706.
  29. Staurengi G, Sadda S, Chakravarthy U, Spaide RF. Proposed lexicon for anatomic landmarks in normal posterior segment spectral-domain optical coherence tomography: the IN\*OCT Consensus. *Ophthalmology.* 2014;121:1572–1578.
  30. Zheng Z, Mast N, Saadane A, Pikuleva IA. Pathways of cholesterol homeostasis in mouse retina responsive to dietary and pharmacologic treatments. *J Lipid Res.* 2015;56:81–97.
  31. Mast N, El-Darzi N, Li Y, Pikuleva IA. Quantitative characterizations of the cholesterol-related pathways in the retina and brain of hamsters. *J Lipid Res.* 2023;64:100401.
  32. Age-Related Eye Disease Study Research Group. The Age-Related Eye Disease Study severity scale for age-related macular degeneration. AREDS Report No. 17. *Arch Ophthalmol.* 2005;123:1484–1498.
  33. Echols BS, Clark ME, Swain TA, et al. Hyperreflective foci and specks are associated with delayed rod-mediated dark adaptation in nonneovascular age-related macular degeneration. *Ophthalmol Retina.* 2020;4:1059–1068.
  34. Beck RW, Moke PS, Turpin AH, et al. A computerized method of visual acuity testing: adaptation of the early treatment of diabetic retinopathy study testing protocol. *Am J Ophthalmol.* 2003;135:194–205.
  35. Arditi A. Improving the design of the letter contrast sensitivity test. *Invest Ophthalmol Vis Sci.* 2005;46:2225–2229.
  36. Weintraub S, Dikmen SS, Heaton RK, et al. Cognition assessment using the NIH Toolbox. *Neurology.* 2013;80(suppl 3):S54–S64.
  37. Weintraub S, Dikmen SE, Heaton RK, et al. The cognition battery of the NIH Toolbox for Assessment of Neurological and Behavioral Function: validation in an adult sample. *J Int Neuropsychol Soc.* 2014;20:567–578.
  38. National Institutes of Health, Northwestern University. *NIH Toolbox for Assessment of Neurological and Behavioral Function: Administrator's Manual.* Bethesda, MD: National Institutes of Health; 2020.
  39. Slotkin J, Nowinski C, Hays R, et al. *NIH Toolbox Scoring and Interpretation Guide.* Bethesda, MD: National Institutes of Health; 2012.
  40. Berlin A, Clark ME, Swain TA, et al. Impact of the aging lens and posterior capsular opacification on quantitative autofluorescence imaging in age-related macular degeneration. *Transl Vis Sci Technol.* 2022;11(10):23.
  41. Polyak SL. *The Retina.* Chicago: University of Chicago Press; 1941.
  42. Schindelin J, Arganda-Carreras I, Frise E, et al. Fiji: an open-source platform for biological-image analysis. *Nat Methods.* 2012;9:676–682.
  43. Early Treatment Diabetic Retinopathy Study Research Group. Classification of diabetic retinopathy from fluorescein angiograms. ETDRS report number 11. *Ophthalmology.* 1991;98:807–822.
  44. Mauschitz MM, Lohner V, Koch A, et al. Retinal layer assessments as potential biomarkers for brain atrophy in the Rhineland Study. *Sci Rep.* 2022;12:2757.
  45. Stout JA, Mahzarnia A, Dai R, et al. Accelerated brain atrophy, microstructural decline and connectopathy in age-related macular degeneration. *Biomedicine.* 2024;12:147.
  46. Medeiros NE, Curcio CA. Preservation of ganglion cell layer neurons in age-related macular degeneration. *Invest Ophthalmol Vis Sci.* 2001;42:795–803.
  47. Kim BJ, Irwin DJ, Song D, et al. Optical coherence tomography identifies outer retina thinning in frontotemporal degeneration. *Neurology.* 2017;89:1604–1611.
  48. Song D, Grieco S, Li YJ, et al. A murine *Rp1* missense mutation causes protein mislocalization and slowly progressive photoreceptor degeneration. *Am J Pathol.* 2014;184:2721–2729.
  49. Leger F, Fernagut PO, Canon MH, et al. Protein aggregation in the aging retina. *J Neuropathol Exp Neurol.* 2011;70:63–68.
  50. Deal JA, Sharrett AR, Rawlings AM, et al. Retinal signs and 20-year cognitive decline in the Atherosclerosis Risk in Communities Study. *Neurology.* 2018;90:e1158–e1166.
  51. Deal JA, Sharrett AR, Albert M, et al. Retinal signs and risk of incident dementia in the Atherosclerosis Risk in Communities study. *Alzheimers Dement.* 2019;15:477–486.
  52. Belmut M, Kurtulus F, Gozkaya O, et al. Evaluation of optical coherence tomography angiographic findings in Alzheimer's type dementia. *Br J Ophthalmol.* 2018;102:233–237.
  53. O'Bryhim BE, Apte RS, Kung N, Coble D, Van Stavern GP. Association of preclinical Alzheimer disease with optical coherence tomographic angiography findings. *JAMA Ophthalmol.* 2018;136:1242–1248.
  54. van de Kreeke JA, Nguyen HT, Konijnenberg E, et al. Optical coherence tomography angiography in preclinical Alzheimer's disease. *Br J Ophthalmol.* 2020;104:157–161.
  55. Biesemeier A, Taubitz T, Julien S, Yoeruek E, Schraermeyer U. Choriocapillaris breakdown precedes retinal degeneration in age-related macular degeneration. *Neurobiol Aging.* 2014;35:2562–2573.
  56. Mullins RF, Johnson MN, Faidley EA, Skeie JM, Huang J. Choriocapillaris vascular dropout related to density of drusen in human eyes with early age-related macular degeneration. *Invest Ophthalmol Vis Sci.* 2011;52:1606–1612.



57. Kar D, Corradetti G, Swain TA, et al. Choriocapillaris impairment is associated with delayed rod-mediated dark adaptation in age-related macular degeneration. *Invest Ophthalmol Vis Sci.* 2023;64:41.
58. Zhang S, Kwapong WR, Yang R, et al. Choriocapillaris changes are correlated with disease duration and MoCA score in early-onset dementia. *Front Aging Neurosci.* 2021;13:656750.
59. Grunewald M, Kumar S, Sharife H, et al. Counteracting age-related VEGF signaling insufficiency promotes healthy aging and extends life span. *Science.* 2021;373:eabc8479.
60. Krytkowska E, Grabowicz A, Mozolewska-Piotrowska K, Ulanczyk Z, Safranow K, Machalinska A. The impact of vascular risk factors on the thickness and volume of the choroid in AMD patients. *Sci Rep.* 2021;11:15106.
61. Hinton DR, Sadun AA, Blanks JC, Miller CA. Optic-nerve degeneration in Alzheimer's disease. *N Engl J Med.* 1986;315:485–487.
62. Blanks JC, Torigoe Y, Hinton DR, Blanks RH. Retinal pathology in Alzheimer's disease. I. Ganglion cell loss in fovea/parafovea retina. *Neurobiol Aging.* 1986;17:377–384.
63. Blanks JC, Schmidt SY, Torigoe Y, Porrello KV, Hinton DR, Blanks RH. Retinal pathology in Alzheimer's disease. II. Regional neuron loss and glial changes in GCL. *Neurobiol Aging.* 1996;17:385–395.
64. Le Couteur DG, Lakatta EG. A vascular theory of aging. *J Gerontol A Biol Sc Med Sci.* 2010;65:102501027.
65. Xu Y, Gao W, Sun Y, Wu M. New insight on microglia activation in neurodegenerative diseases and therapeutics. *Front Neurosci.* 2023;17:1308345.
66. Jorfi M, Maaser-Hecker A, Tanzi RE. The neuroimmune axis of Alzheimer's disease. *Genomic Med.* 2023;15:6.
67. Rahmati M, Yon DK, Lee SW, et al. New-onset neurodegenerative diseases as long-term sequelae of SARS-CoV-2 infection: a systematic review and meta-analysis. *J Med Virol.* 2023;95:e28909.